

FIGURE LEGENDS

Figure 1. Chest X-ray revealed right pneumothorax.

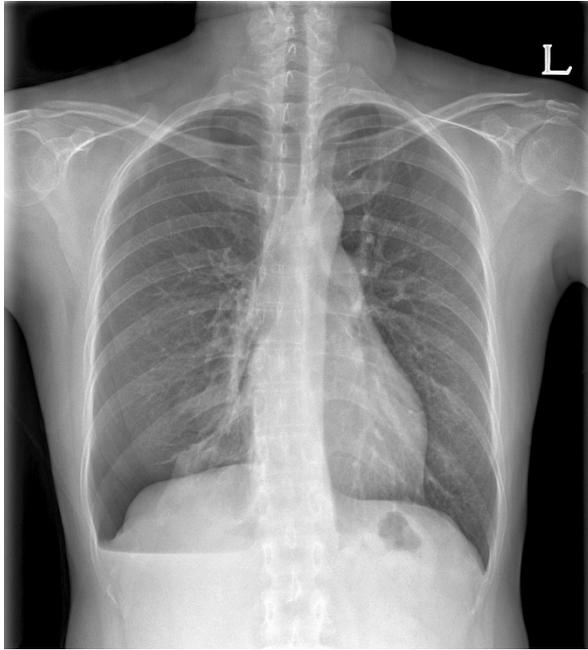

Figure 2. Chest X-ray revealed right pneumothorax and calcified pleura in right lower lung.

