

Provisionally accepted for publication

CASE REPORT

Meigs syndrome secondary to adult granulosa cell tumor with elevated CA125 levels: A case report

Short title: Meigs syndrome secondary to AGCT with elevated CA-125 level

Doi: 10.36129/jog.2022.65

Hwa Yeon **Choi**¹, Jung-Woo **Park**^{1*}

¹Department of Obstetrics and Gynecology, Dong-A University, College of Medicine, Busan, Republic of Korea

*Corresponding author:

Jung-Woo **Park**, MD, PhD

Department of Obstetrics and Gynecology, Dong-A University College of Medicine, 26 Daesingongwon-ro, Seo-gu, Busan, 49201, Korea

E-mail: mdpjw1216@gmail.com

ORCID: Hwa Yeon Choi 0000-0002-8031-387X, Jung-Woo Park 0000-0001-6154-0834

Word count: 1,481

Abstract

Background: Meigs syndrome is defined as an ovarian tumor combined with ascites and hydrothorax. The underlying pathophysiology of ascites and pleural effusion in Meigs syndrome is not determined; however, these conditions will resolve after the resection of the ovarian tumor. Meigs syndrome with CA125 elevation is a rare benign condition, mimicking advanced ovarian cancer.

Case presentation: We report the case of a 44-year-old woman who presented with severe dyspnea and distended abdomen. Her serum CA125 level was 948 IU/mL. Computed tomography scans revealed a large pelvic mass, ascites, and bilateral exudative pleural effusions. Considering the suspicion of ovarian cancer, the patient underwent total abdominal hysterectomy, bilateral salpingo-oophorectomy, and pelvic lymph node dissection. Accordingly, an adult granulosa cell tumor, stage IA, was confirmed. Ascites with pleural effusions completely resolved after surgery. Meigs syndrome was finally diagnosed based on spontaneous resolution of the accumulated fluids after the removal of the ovarian tumor. Further, the postoperative CA125 level dropped to the normal range. The patient has remained disease-free for 2 years and is receiving follow-up examinations regularly without adjuvant treatment.

Conclusions: Meigs syndrome with elevated CA125 may lead to misdiagnosis of advanced ovarian cancer. If there is no evidence of malignant cells on cytology of the pleural effusion or ascites, Meigs syndrome should be considered.

Keywords: Meigs syndrome; carbohydrate antigen 125 (CA125); adult granulosa cell tumor

Introduction

Meigs syndrome is defined as an ovarian tumor coupled with ascites and pleural fluids, which are spontaneously resolved after the removal of the ovarian tumor [1-2]. The pathophysiology of ascites and pleural fluids in Meigs syndrome remains uncertain owing to the rarity of the disease occurring in approximately 1% of all ovarian tumors [3].

It is important to differentiate Meigs syndrome from ovarian cancer. Even though the clinical features of these diseases, including ovarian tumor, ascites, and hydrothorax are similar, prognoses are markedly different. Although Meigs syndrome is a benign condition, it is occasionally accompanied by elevation of carbohydrate antigen 125 (CA125) levels, a vital marker of ovarian cancer which accounts for 47% of all gynecologic cancer-related deaths [4]. Accordingly, CA125 elevation in Meigs syndrome is considered as a challenge in diagnosis. Moreover, such cases caused by adult granulosa cell tumor are extremely rare and only two cases have been reported to date [5-6].

In this paper, we have reported a case of Meigs syndrome secondary to an adult granulosa cell tumor (AGCT) with CA125 elevation, mimicking advanced ovarian cancer.

Case presentation

A 44-year-old woman with a history of two previous pregnancies presented to the emergency room with persistent dyspnea and distended abdomen for 1 month. She complained of amenorrhea for the last three months without any noted medical and surgical history. Physical examinations showed coarse breath sounds in both lung fields and a large palpable mass in the lower abdomen. Her serum CA125 level was elevated at 948 IU/mL.

An initial chest radiograph (Figure 1) revealed massive bilateral pleural effusion, which was more severe on the left side. Further, chest computed tomography (CT) scans demonstrated pleural thickening at dependent portions of both lungs and bilateral pleural fluids. Accordingly, diagnostic and therapeutic thoracentesis was performed and the presence of an exudative pleural fluid, was confirmed by a fluid to serum lactate dehydrogenase ratio of 0.8. The cytology of the pleural fluid was negative for malignancy. Ultrasonography showed a normal uterus with endometrial thickness of 7 mm. There was a large heterogenous solid mass that filled the lower abdomen, along with ascites. Further, abdominopelvic CT scans identified a multilobulated pelvic mass of 19 cm, presumed to be originated from the ovary (Figure 2). Considering clinical and radiological findings, ovarian cancer with pulmonary metastasis was suspected. The elevated serum CA125 level favored a diagnosis of ovarian malignancy. Accordingly, pigtail catheters were placed to drain the bilateral pleural effusions and manage the persistent dyspnea before performing the operation.

Based on the observations during the laparotomy, the uterus and the left adnexa were normal. The right ovarian mass measured 23 × 20 × 10 cm and bloody ascites were present. Accordingly, cytoreductive surgery was performed because the ovarian malignancy could not be excluded. The patient subsequently underwent total abdominal hysterectomy and bilateral salpingo-oophorectomy with pelvic lymph node dissection. On postoperative day 7, bilateral

pleural effusions were completely resolved on chest radiography (Figure 3) and ascites disappeared simultaneously.

The pathologic examination confirmed a diagnosis of adult granulosa cell tumor (AGCT) of the ovary. Further, the evaluation of ascites and the resected pelvic lymph nodes showed no evidence of malignancy. The stage of AGCT was IA based on the International Federation of Obstetrics and Gynecology classification. Meigs syndrome was finally diagnosed based on spontaneous resolution of the ascites and pleural effusion after removal of AGCT. Furthermore, the patient had developed pulmonary embolism and deep vein thrombosis as postoperative complications and was treated with 20 mg daily dose of rivaroxaban. The patient was discharged 15 days after the surgery in stable condition.

At 2 months postoperatively, the serum CA125 level had dropped to 22.4 IU/mL. Further, pulmonary thromboembolism and deep vein thrombosis were completely resolved after 6 months. The patient has remained disease-free for 2 years and ascites and pleural effusions did not recur. She is receiving regular follow-up examinations, consisting of clinical examination and periodic CT scans, without adjuvant therapy.

Discussion

The underlying mechanisms for developing ascites and pleural effusion in Meigs syndrome are still unclear. However, several hypotheses have been proposed. The presence of ascites in patients with Meigs syndrome has been suggested to be caused by fluid leakage from the tumor itself, as well as the lymphatic blockage caused by tumor pressure on the abdominal and pelvic lymphatics [1]. Furthermore, the vascular endothelial growth factor is believed to contribute to the production of peritoneal and pleural fluids by enhancing capillary permeability [7]. Additionally, it is proposed that the cause of pleural effusion might be direct translocation of the ascites via diaphragmatic pores [8]. The pleural effusion is classified with Light's criteria as an exudate and is predominantly right sided [9].

CA125 is valuable in distinguishing between benign and malignant tumors in patients with pelvic masses. Approximately 80% of patients with advanced ovarian cancer have elevated serum CA125 levels beyond 30–35 IU/mL [10]. In this regard, the presence of ovarian tumors, together with ascites, pleural effusion, and an elevated CA125 level strongly suggest an ovarian cancer with peritoneal and pleural dissemination.

Nevertheless, the CA-125 is also expressed by epithelial cells in the endocervix, endometrium, and fallopian tubes of normal adults [10]. It is also present in mesothelial cells of the pleura and peritoneum, particularly in the presence of inflammation and adhesions [11]. Approximately 1% of healthy women present increased CA-125 levels (>35 IU/mL) [10]. CA-125 levels may increase in various benign conditions, such as benign ovarian tumor, uterine fibroids, and endometriosis [12]. Moreover, both non-malignant ascites and pleural effusion are associated with elevated CA-125 levels. The mechanism and prevalence of Meigs syndrome with elevated CA125 levels remain unclear. It has been suggested that free fluids in peritoneal and pleural cavities may lead to irritation and subsequent inflammation, and result in production of excessive CA125 [13].

Granulosa cell tumors (GCTs) of the ovaries are pure sex-cord tumors and represent 2–5% of all malignant ovarian neoplasms [14]. Two distinguishable subgroups exist: AGCTs and juvenile granulosa cell tumors. AGCTs of the ovary are the most common type, comprising 90–97% of

all GCTs, and mostly occur in middle-aged postmenopausal women [14]. Accordingly, the common manifestations are vaginal bleeding, palpable abdominal mass, and abdominal pain [15]. Further, menstrual irregularities and amenorrhea have also been reported [15]. Most patients have one or more symptoms, but some patients (14.3–22.5%) are asymptomatic [16–17].

Inhibin B and anti-mullerian hormone, formed in granulosa cells and secreted from GCTs, can be used as tumor markers for predicting primary and recurrent diseases [18]. In addition to hormonal markers, efforts have been made to predict GCT by applying CA125, a peptide epitope of mucin, which is widely used as a vital biomarker for the screening, detection, and progression of epithelial ovarian cancer [19]. The study by Yesilyurt et al. [20] revealed that serum CA125 levels were significantly higher in patients with GCT than in those with benign ovarian cysts. Accordingly, in their study, the median CA125 level of patients with GCT was 64.5 ± 130.3 IU/mL. In contrast to this study, Lee et al. [16] reported that only 10 patients (9.8%) among 76 patients with AGCT had elevated preoperative serum CA125 levels beyond 35 IU/mL. Considering these observations, whether the serum CA125 levels increase in patients with GCT remains controversial. Further studies are needed to determine the clinical application of CA125 as an indicator for predicting GCT.

Meigs syndrome is a benign disease characterized by ovarian tumor, ascites, and hydrothorax. However, it occasionally presents with elevated CA125 which is an essential marker of ovarian cancer. Accordingly, it might be misdiagnosed as advanced ovarian cancer. The standard treatment of advanced ovarian cancer is cytoreductive surgery followed by adjuvant platinum-based chemotherapy [21]. In the first and second-line adjuvant chemotherapy in patients affected by ovarian cancer, the combined use of bevacizumab, an antiangiogenic agent, significantly improves progression-free survival [21]. To achieve a personalized therapeutic strategy, it is necessary to preoperatively evaluate the conditions of gynecologic cancer patients [22].

In our case, malignant cells were not found in ascites and pleural effusions, which is consistent with benign diseases such as Meigs syndrome. Physicians should consider the limitations of CA125 in differentiating benign and malignant ovarian tumors. For a precise diagnosis of Meigs syndrome, it is important to confirm the pathology of the ovarian tumor and postoperative resolution of ascites and pleural effusion. Misdiagnosis in patients with Meigs syndrome can delay the appropriate treatment and even lead to deterioration of the patient's condition.

Conclusion

Meigs syndrome with CA125 elevation caused by AGCT is extremely rare. Although elevated CA125 in AGCT is controversial, it should be noted that CA125 may be elevated in various benign conditions including Meigs syndrome. Excessive increased CA125 levels in Meigs syndrome may lead to the misdiagnosis of advanced ovarian cancer owing to similar clinical characteristics. Accordingly, if malignant cells are not detected in ascites and pleural effusion, Meigs syndrome should be considered despite CA125 elevation.

Abbreviations

Carbohydrate antigen 125 (CA125)

Computed tomography (CT)

Adult granulosa cell tumor (AGCT)

Compliance with Ethical Standards

Ethical approval

Not applicable.

Informed consent

The patient signed an informed consent form.

Study registration

Not applicable.

Data availability

The datasets used and/or analyzed during the current study are available from the corresponding author on reasonable request.

Competing interests

The authors declare that they have no competing interests.

Funding

None.

Authors' contribution

H.Y.C. and J.P.; Conceptualization. H.Y.C.: Investigation; J.P.: Methodology; J.P.: Project administration; H.Y.C. and J.P.: Resources; H.Y.C.: Visualization; H.Y.C.: Writing-Original draft; J.P.: Writing-review & Editing; and J.P.: Supervision.

References

1. Meigs JV, Cass JW. Fibroma of the ovary with ascites and hydrothorax: with a report of seven cases. *Am J Obstet Gynecol.* 1937;33:249-67. Doi: 10.1016/S0002-9378(37)80015-0.
2. Meigs JV. Fibroma of the ovary with ascites and hydrothorax—Meigs' syndrome. *Am J Obstet Gynecol.* 1954;67:962-87. doi: 10.1016/0002-9378(54)90258-6.
3. Saha S, Robertson M. Meigs' and Pseudo-Meigs' syndrome. *Australas. J. Ultrasound Med.* 2012;15:29-31. doi: 10.1002/j.2205-0140.2012.tb00140.x.
4. Berek JS, Renz M, Kehoe S, Kumar L, Friedlander M. Cancer of the ovary, fallopian tube, and peritoneum: 2021 update. *Int J Gynecol Obstet.* 2021;155:61-85. doi: 10.1002/ijgo.13878.
5. Yang ST, Cheng M, Lai CR, Shen SH, Lee WL, Wang PH. Meigs' syndrome and adult-type granulosa cell tumor. *Taiwan J Obstet Gynecol.* 2021;60:1116-1120. doi: 10.1016/j.tjog.2021.09.028.
6. Choi K, Lee HJ, Pae JC, Oh SJ, Lim SY, Cho EY, et al. Ovarian Granulosa Cell Tumor presenting as Meigs' Syndrome with elevated CA125. *Korean J Intern Medicine.* 2005;20:105-9. doi: 10.3904/kjim.2005.20.1.105.
7. Ishiko O, Yoshida H, Sumi T, Hirai K, Ogita S. Vascular endothelial growth factor levels in pleural and peritoneal fluid in Meigs' syndrome. *Eur J Obstet Gynecol Reprod Biol.* 2001;98:129-30. doi: 10.1016/S0301-2115(01)00290-1.
8. Hou YY, Peng L, Zhou M. Meigs syndrome with pleural effusion as initial manifestation: A case report. *World J Clin Cases.* 2021;9(21):5972-9. doi: 10.12998/wjcc.v9.i21.5972
9. Krenke R, Maskey-Warzechowska M, Korczynski P, Zielinska-Krawczyk M, Klimiuk J, Chazan R, et al. Pleural Effusion in Meigs' Syndrome—Transudate or Exudate? *Medicine.* 2015;94(49):e2114. doi: 10.1097/MD.0000000000002114.
10. Charkhchi P, Cybulski C, Gronwald J, Wong FO, Narod SA, Akbari MR. CA125 and ovarian cancer: a comprehensive review. *Cancers.* 2020;12:3730. doi: 10.3390/cancers12123730.
11. Kabawat SE, Bast RC, Bhan AK, Welch WR, Knapp RC, Colvin RB. Tissue distribution of a coelomic epithelium related antigen recognized by the monoclonal antibody OC 125. *Int J Gynecol Pathol.* 1983;2:275-85. doi: 10.1097/00004347-198303000-00005.
12. Bumah P. Benign conditions associated with raised serum CA-125 concentration. *J Surg Oncol.* 2000;75:264-5. doi: 10.1002/1096-9098(200012)75:4<264::AID-JSO7>3.0.CO;2-Q.
13. Mui MP, Tam K, Tam F, Ngan H. Coexistence of struma ovarii with marked ascites and elevated CA-125 levels: case report and literature review. *Arch Gynecol Obstet.* 2009;279:753-7. doi: 10.1007/s00404-008-0794-1.

14. Al Harbi R, McNeish L, El-Bahrawy M. Ovarian sex cord-stromal tumors: an update on clinical features, molecular changes, and management. *Int J Gynecol Cancer*. 2021;31:161-8. doi: 10.1136/ijgc-2020-002018.
15. Levin G, Zigron R, Haj-Yahya R, Matan L, Rottenstreich A. Granulosa cell tumor of ovary: A systematic review of recent evidence. *Eur J Obstet Gynecol Reprod Biol*. 2018;225:57-61. doi: 10.1016/j.ejogrb.2018.04.002.
16. Lee IH, Choi CH, Hong DG, Song JY, Kim YJ, Kim KT, et al. Clinicopathologic characteristics of granulosa cell tumors of the ovary: a multicenter retrospective study. *J Gynecol Oncol*. 2011;22:188-95. doi: 10.3802/jgo.2011.22.3.188.
17. Sun H, Lin H, Jao M, Wang K, Liou W, Hung Y, et al. A long-term follow-up study of 176 cases with adult-type ovarian granulosa cell tumors. *Gynecol Oncol*. 2012; 124: 244-9. doi: 10.1016/j.ygyno.2011.10.015.
18. Kottarathil VD, Antony MA, Nair IR, Pavithran K. Recent advances in granulosa cell tumor ovary: a review. *Indian J Surg Oncol*. 2013;4:37-47.
19. Felder M, Kapur A, Gonzalez-Bosquet J, Horibata S, Heintz J, Albrecht R, et al. MUC16 (CA125): tumor biomarker to cancer therapy, a work in progress. *Molecular Cancer*. 2014;13:129. doi: 10.1186/1476-4598-13-129.
20. Yesilyurt H, Tokmak A, Guzel AI, Simsek HS, Terzioglu SG, Erkaya S, et al. Parameters for predicting granulosa cell tumor of the ovary: a single center retrospective comparative study. *Asian Pac J Cancer Prev*. 2014;15:8447-50.
21. Musella A, Vertechy L, Romito A, Marchetti C, Giannini A, Sciuga V, et al. Bevacizumab in ovarian cancer: state of the art and unanswered questions. *Chemotherapy*. 2017;62(2):111-20. doi: 10.1159/000448942.22.
22. D'Oria O, D'Auge TG, Baiocco E, Vincenzoni C, Mancini E, Bruno V, et al. The role of preoperative frailty assessment in patients affected by gynecological cancer: a narrative review. *Ital J Gynaecol Obstet*. 2022;34(2): 76-83. doi: 10.36129/jog.2022.34.

Figure Legends

Figure 1. Initial chest radiography revealed pleural effusions in both lung fields, which were more severe on the left side.

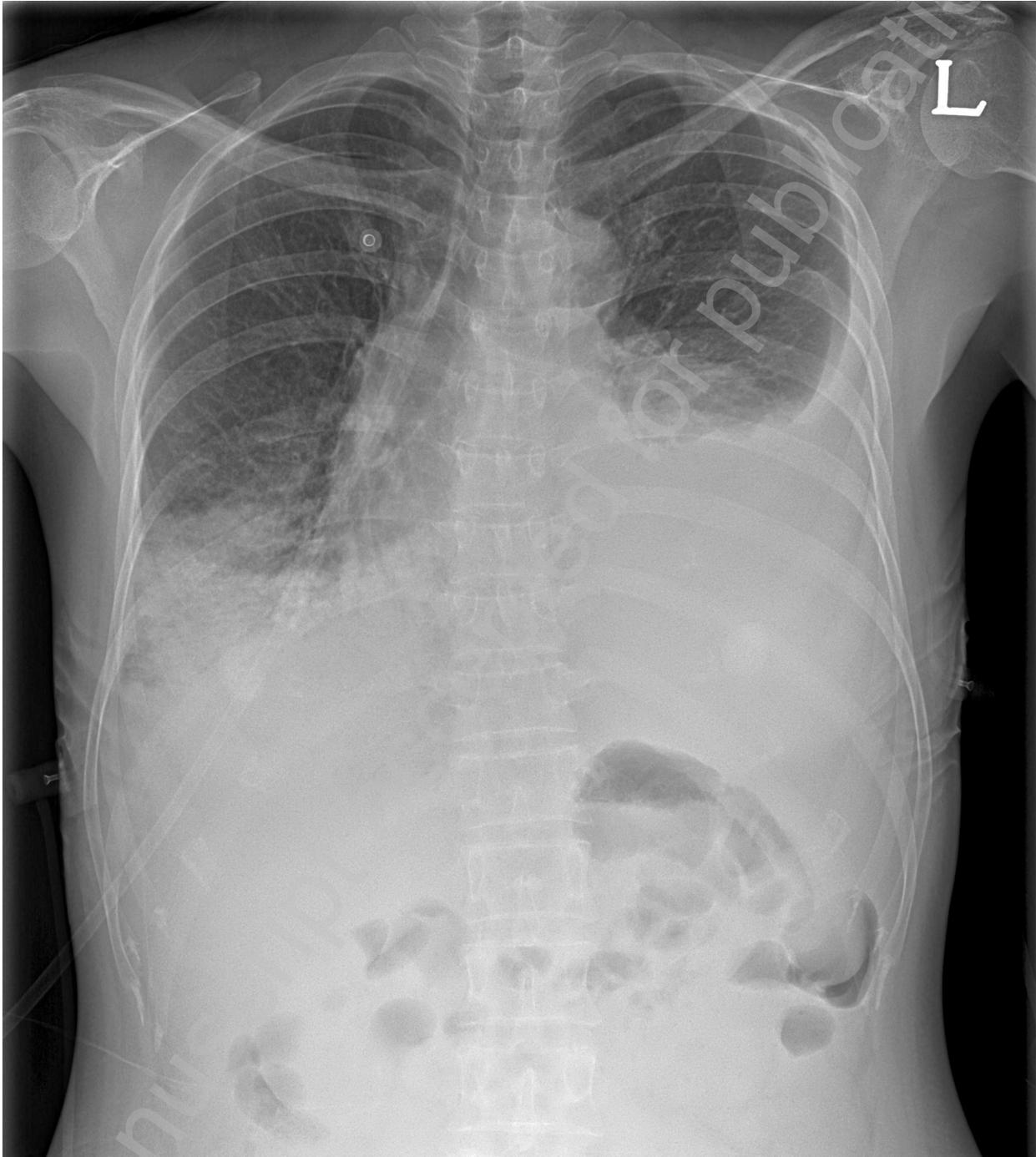

Figure 2. Coronal plane of abdominopelvic and chest CT disclosed a huge multilobulated pelvic mass. Ascites and bilateral pleural effusions were present.

CT, computed tomography

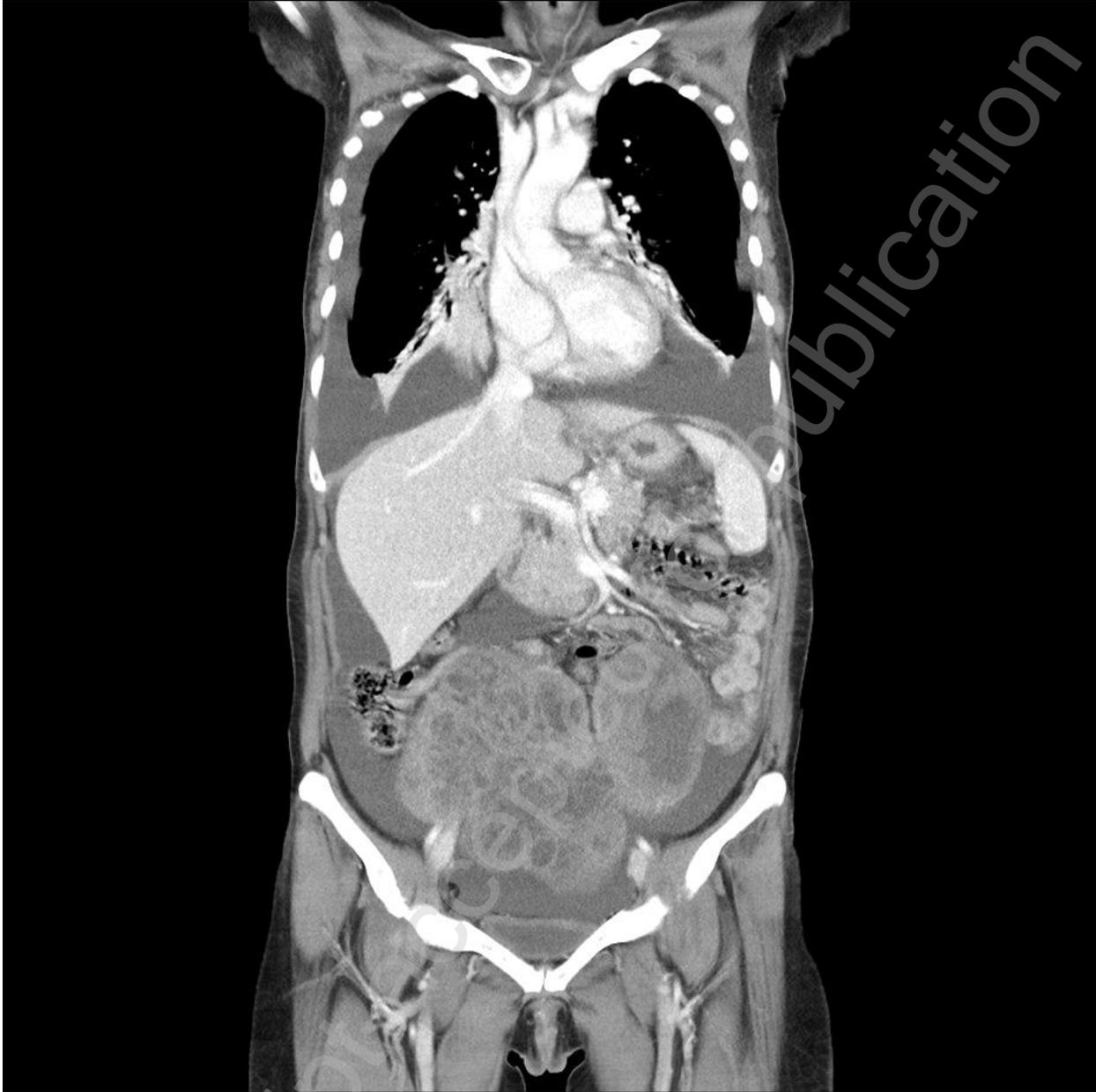

Figure 3. A follow-up chest radiograph on postoperative day 7 revealed that bilateral pleural effusions were completely resolved.

