

























**Figure 3.** Timeline of the salient events.



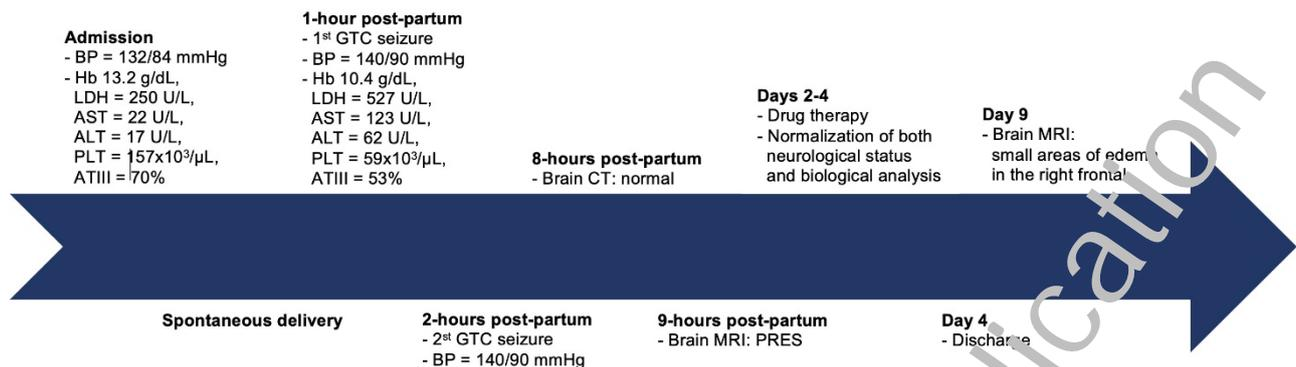

**Figure 4.** Follow-up brain MRI performed on day 9 showed significant radiological improvement and did not detect any anomalies in the occipital lobe (3a) and in the cerebellum (3c). There were only small areas of edema in the right frontal lobe (3b).

